Total percutaneous femoral vessels cannulation for minimally invasive mitral valve surgery

Matteo Pozzi^{1,2}, Roland Henaine¹, Daniel Grinberg¹, Jacques Robin¹, Christine Saroul³, Bertrand Delannoy³, Olivier Desebbe³, Jean-François Obadia¹

¹Department of Cardiac Surgery, "Cardiothoracic Hospital Louis Pradel", Hospices Civils de Lyon, "Claude Bernard" University, Lyon, France; ²Ph.D. School in Cardiovascular Science, Cardiovascular Surgery Unit, University of Verona Medical School, Verona, Italy; ³Department of Anesthesia-Reanimation, "Cardiothoracic Hospital Louis Pradel", Hospices Civils de Lyon, "Claude Bernard" University, Lyon, France *Corresponding to:* Jean-François Obadia. Department of Cardiac Surgery, "Cardiothoracic Hospital Louis Pradel", Hospices Civils de Lyon, "Claude Bernard" University, 28 Avenue du Doyen Jean Lépine, 69500 Lyon-Bron, France. Email: mpozzi1979@gmail.com.

Background: Minimally invasive mitral valve surgery (MIMVS) has experienced several technological changes in the last two decades. Our aim was to describe one of the most recent improvements, the utilization of a total percutaneous femoral vessels cannulation technique during MIMVS.

Methods: We performed a retrospective observational analysis of this technique among 300 consecutive MIMVS patients, with particular focus on cannulation aspects of MIMVS, its success rate and potential complications.

Results: From October 2008 to December 2012, 300 patients (60% males) were operated on. Mean age was 62.9 ± 16.4 years. Indications for operation included mitral valve repair (93%) and mitral valve replacement (7%). Two femoral arterial catheterizations failed and required conversion to sternotomy. The complications on the arterial side were: 5 (1.6%) cases of bleeding during the introduction of Prostar leading to a preoperative surgical hemostasis; 2 (0.6%) retroperitoneal bleeds during cardiopulmonary bypass requiring difficult surgical control but with an uneventful follow-up; 6 (2%) bleeding episodes after removal of the arterial cannula easily controlled by direct surgical revision; 1 (0.3%) arterio-venous fistula requiring a surgical correction on postoperative day 32; 1 (0.3%) patient had a transitory claudication due to a superficial femoral artery thrombosis progressively compensated by the collateral circulation. There were no postoperative bleeding complications. There were no other complications linked to the femoral cannulations or to the groin occurred during the follow-up. The percentage of uneventful arterial cannulations was 80% among the first 50 patients (N=10 out of 50) and 98.8% thereafter (N=3 out of 250).

Conclusions: Total percutaneous femoral vessels cannulation technique is particularly suitable for MIMVS with a high success rate and few complications after a short learning curve. With the advent of the percutaneous approach, the traditional complications of the groin incision have completely disappeared in modern operations with no groin infection, hematoma or lymphocele.

Keywords: Complications; femoral artery; mitral valve; minimally invasive; percutaneous



Submitted Aug 08, 2013. Accepted for publication Aug 30, 2013. doi: 10.3978/j.issn.2225-319X.2013.08.02 Scan to your mobile device or view this article at: http://www.annalscts.com/article/view/2884/3800

Introduction

Minimally invasive mitral valve surgery (MIMVS) using various approaches was first performed in the second half of the 1990s by different surgical teams (1-3). Thereafter, a growing number of technological improvements have made MIMVS safe, easier and routinely performed in several experienced centers.

Femoral vessel cannulation was progressively performed through smaller incisions and minimal dissection limited to the anterior face of the vessels. More recently, percutaneous femoral vessel cannulation became possible using closure devices with several potential advantages. Percutaneous femoral vein cannulation is technically easy and already widely used in many surgical and interventional procedures. On the arterial side, the closure of the vessel is more difficult, requiring a specific closing device. Prostar (Abbott Vascular, Abbott Park, IL, USA), a percutaneous arterial access closure device, consists of a sheath containing four needles connected to two braided sutures. It has proven to be safe and efficacious in the setting of endovascular treatment of thoracic and abdominal aortic aneurysms (4-6) and transcatheter aortic valve implantation (TAVI) (7-9). Our surgical team has already reported its application in the setting of MIMVS (10).

The aim of the present study is to describe the utilization of a total percutaneous femoral vessels cannulation technique during video-assisted MIMVS among 300 consecutive patients, with particular emphasis on cannulation results, its success rate and potential complications.

Methods

We performed a retrospective observational analysis of our experience with the total percutaneous femoral vessel cannulation technique in over 300 consecutive MIMVS patients. Our hospital Institutional Review Board approval was obtained. Written informed consent for every data analysis was not obtained since according to French legislation, this observational study did not modify existing diagnostic or therapeutic strategies. Demographics, preoperative, intraoperative and postoperative data were retrieved and collected from our patients' medical charts.

The primary endpoint of our study was the rate of femoral vessels and/or groin complications. Success rate at the femoral artery access site was defined as an adequate hemostasis assured by Prostar deployment without the need for surgical or interventional correction. Continuous variables were expressed as mean ± 1 standard deviation. Categorical variables were expressed as counts or percentages.

Patients with mitral valve disease were operated on according to current recommendations (11,12). Preoperative evaluation encompassed: history, physical examination (femoral arterial pulse), echocardiography, coronary angiography or computed tomography (if indicated), ultrasound evaluation of carotid and lower limb arteries.

Surgical technique (13)

Under general anesthesia, infra-inguinal puncture carefully

targeted the anterior wall of the mid-common femoral artery before venous cannulation to avoid arterial puncture under systemic heparinization. A guidewire was introduced and the correct position verified in the descending aorta with transoesophageal echocardiography (TOE). Heparin was administered to the patient. Blunt dissection of the subcutaneous tissue all the way down to the femoral artery with a mosquito clamp is of utmost importance to allow a perfect introduction of the Prostar (*Figure 1*). Subsequently, an arterial cannula (usually 17 Fr; Maquet, Orleans, France) was inserted.

The percutaneous venous cannulation was performed on the contralateral side (usually the right) to reduce the risk of arterio-venous fistula (*Figure 2*). We utilized a 23/25 Fr two-stage single cannula (Estech Inc., Danville, CA, USA) placed up to the superior vena cava using TOE guidance, with satisfactory venous drainage achieved using a centrifugal pump (Medtronic Biomedicus, Eden Prairie, MN, USA). After the end of the procedure and cannula withdrawal, venous and arterial access were closed by skin purse-string stitch and Prostar dual stitch, respectively.

The surgical access was represented by an anterolateral minithoracotomy (3-5 cm) through the fourth right intercostal space. The optique was introduced in the same intercostal space at the level of the mid axillary line while the transthoracic aortic clamp was placed via the fifth intercostal space (*Figure 3*). Intraoperative images of the camera (10 mm, 30° endoscope) were recorded and projected on two monitors in order to allow good visualization by each surgeon. Cardioplegia was delivered directly into the ascending aorta.

At the end of the surgical procedure, after cardiopulmonary bypass weaning, the venous cannula was removed first. Local hemostasis was obtained with a simple skin stich and manual compression on the right groin. On the other side, after protamine administration, the left femoral cannula was removed and artery closure was assured by pulling down the two braided sutures of the Prostar (*Figure 4*). During this maneuver, it is very important to irrigate the sutures in order to help slide the knot down. A 24-hour compression was applied on both sides.

Results

From October 2008 to December 2012, 300 patients were operated on for MIMVS at our institution. Mean age was 62.9±16.4 [26-93] years with a predominance of males (60%). Indications for operation were: mitral regurgitation leading

Annals of cardiothoracic surgery, Vol 2, No 6 November 2013



Figure 1 Introduction of Prostar.

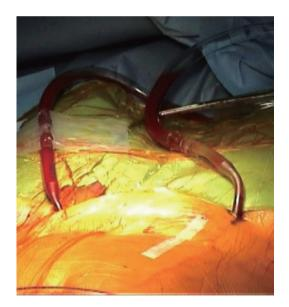

Figure 2 Total percutaneous femoral vessels cannulation technique with the arterial cannula on the left side of the patient and the venous cannula on the right side.

to mitral valve repair (93%), mitral stenosis or non dystrophic mitral regurgitation leading to mitral valve replacement (7%).

Given that the only venous cannulation complication was an arterio-venous fistula at the beginning of our experience, we now avoid the puncture of both vessels on the same side.

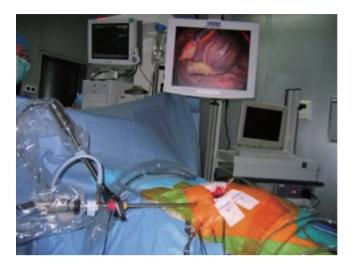

Figure 3 Antero-lateral right minithoracotomy (3-5 cm) through the fourth intercostal space.



Figure 4 Percutaneous hemostasis assured by Prostar device pulling down the two braided sutures.

Two patients were converted to standard sternotomy due to difficult progression of the guidewire in calcified arteries. The complications on the arterial side were:

- ✤ 5 (1.6%) bleeding events during the introduction of the percutaneous closure device leading to a preoperative surgical hemostasis and the possibility to switch to the contralateral artery;
- 2 (0.6%) retroperitoneal bleeding events during cardiopulmonary bypass requiring difficult surgical

control and blood transfusion but with an uneventful follow-up;

- 6 (2%) bleeding events after removal of the arterial cannula that were easily controlled by direct surgical revision;
- 1 (0.3%) patient had a transitory claudication due to a superficial femoral artery thrombosis progressively compensated by the collateral circulation.

There were no postoperative bleeding complications. No other complications linked to the femoral cannulations (infection, lymphocele or significant hematoma) occurred during the follow-up. The percentage of uneventful arterial cannulations was 80% among the first 50 patients (N=10 out of 50) and 98.8% thereafter (N=3 out of 250).

Discussion

MIMVS offers a less invasive approach to our patients suffering from mitral valve disease. The technical advances introduced in this field since the second half of the 1990s have meant that the results and outcomes are at least comparable to those of standard mitral valve surgery performed via median sternotomy as highlighted in a large meta-analysis including more than 13,000 patients (14). Moreover, among these innovations, percutaneous femoral vessels cannulation improves patient cosmesis and satisfaction. Here, we concentrate our report on percutaneous femoral vessels cannulation technique in a single-center series of 300 consecutive MIMVS patients.

The success rate in term of adequate hemostasis at the arterial access site was 95.8%, which is comparable with previous studies utilizing the same percutaneous closure device (5,7,9). In a recent literature review analyzing the efficacy and safety of Prostar in the setting of percutaneous endovascular aortic aneurysms repair, the weighted average success rate in term of access site was calculated as 91%, however it included various studies with different endpoint definitions (4). Some authors have highlighted the role of ultrasound-guided femoral artery puncture in order to improve the success rate at the access site (15-17), we find that this technique is helpful in complex cases like severe obesity, but is not necessary on a daily basis.

The impact of the learning curve on the success rate at the access site has been clearly demonstrated in our analysis as the rate of uneventful cannulations increased from 80% in the first 50 patients to 98.8% in the following cases. Bechara *et al.* found a strong trend for decreasing failure rate over time (P<0.007) since the beginning of their percutaneous endovascular aortic aneurysm repair program. Moreover, they found that the predicted probability of closure failure decreased from 45% per patient at the time of the program initiation to 5% per patient at the end of the 30-month period (6). In a similar manner Hayashida *et al.* identified early center experience as a predictor of major vascular complications and Prostar failure using univariate and multivariate analysis in a prospective cohort of TAVI patients (8,18). It is essential to stress the importance of the learning curve as it can underestimate the potential benefits, especially in short/intermediate term studies.

Percutaneous femoral vein cannulation was easy with no preoperative, intraoperative or postoperative bleeding (besides minor postoperative hematoma) linked to the percutaneous venous cannulation. The safety of the utilization and management of large (up to 24 Fr) percutaneous venous cannulae has been previously outlined (19). Utilization of Prostar has also been described for the femoral vein closure, which in our experience is not mandatory. We can predict that the future development of percutaneous and trans-septal mitral valve repair using smaller puncture (18 Fr for Mitraclip instead of 24 Fr in our series) will be very safe in terms of vessel approach.

In our series we have not experienced any groin complications such as infection, significant hematoma or lymphocele. A recent literature review by Schmitto *et al.* showed that there is an additional risk of groin complications associated with standard surgical femoral vessels exposure in MIMVS and these complications account for morbidity unseen with conventional sternotomy (20).

Our study displays of course several limitations. Firstly, this is a single-center study which is retrospective and observational in design. We have no comparison with sternotomy in terms of procedural time, total hospital stay and time to ambulation recovery, which could help understand if MIMVS with percutaneous cannulation can effectively reduce resource requirement and if so, lead to cost savings for public healthcare.

In conclusion, total percutaneous approach is particularly adapted to the concept of less invasive cardiac surgery with a high success rate after a short learning curve. With the advent of the percutaneous approach, the traditional complications of the groin incision have completely disappeared with no groin infection, lymphocele or significant hematoma.

Acknowledgements

Disclosure: The authors declare no conflict of interest.

References

- 1. Navia JL, Cosgrove DM 3rd. Minimally invasive mitral valve operations. Ann Thorac Surg 1996;62:1542-4.
- Cohn LH, Adams DH, Couper GS, et al. Minimally invasive cardiac valve surgery improves patient satisfaction while reducing costs of cardiac valve replacement and repair. Ann Surg 1997;226:421-6; discussion 427-8.
- Carpentier A, Loulmet D, Carpentier A, et al. Open heart operation under videosurgery and minithoracotomy. First case (mitral valvuloplasty) operated with success. C R Acad Sci III 1996;319:219-23.
- Haulon S, Hassen Khodja R, Proudfoot CW, et al. A systematic literature review of the efficacy and safety of the Prostar XL device for the closure of large femoral arterial access sites in patients undergoing percutaneous endovascular aortic procedures. Eur J Vasc Endovasc Surg 2011;41:201-13.
- Krajcer Z, Strickman N, Mortazavi A, et al. Singlecenter experience of percutaneous abdominal aortic aneurysm repair with local anesthesia and conscious sedation: technique and results. J Cardiovasc Surg (Torino) 2012;53:695-706.
- Bechara CF, Barshes NR, Pisimisis G, et al. Predicting the learning curve and failures of total percutaneous endovascular aortic aneurysm repair. J Vasc Surg 2013;57:72-6.
- Cockburn J, de Belder A, Brooks M, et al. Large calibre arterial access device closure for percutaneous aortic valve interventions: use of the Prostar system in 118 cases. Catheter Cardiovasc Interv 2012;79:143-9.
- Hayashida K, Lefèvre T, Chevalier B, et al. True percutaneous approach for transfemoral aortic valve implantation using the Prostar XL device: impact of learning curve on vascular complications. JACC Cardiovasc Interv 2012;5:207-14.
- Durand E, Borz B, Godin M, et al. Transfemoral aortic valve replacement with the Edwards SAPIEN and Edwards SAPIEN XT prosthesis using exclusively local anesthesia and fluoroscopic guidance: feasibility and 30day outcomes. JACC Cardiovasc Interv 2012;5:461-7.

Cite this article as: Pozzi M, Henaine R, Grinberg D, Robin J, Saroul C, Delannoy B, Desebbe O, Obadia JF. Total percutaneous femoral vessels cannulation for minimally invasive mitral valve surgery. Ann Cardiothorac Surg 2013;2(6):739-743. doi: 10.3978/j.issn.2225-319X.2013.08.02

- Vergnat M, Finet G, Rioufol G, et al. Percutaneous femoral artery access with Prostar device for innovative mitral and aortic interventions. Eur J Cardiothorac Surg 2011;39:600-2.
- 11. Vahanian A, Baumgartner H, Bax J, et al. Guidelines on the management of valvular heart disease: The Task Force on the Management of Valvular Heart Disease of the European Society of Cardiology. Eur Heart J 2007;28:230-68.
- Joint Task Force on the Management of Valvular Heart Disease of the European Society of Cardiology (ESC), European Association for Cardio-Thoracic Surgery (EACTS), Vahanian A, et al. Guidelines on the management of valvular heart disease (version 2012). Eur Heart J 2012;33:2451-96.
- Obadia JF. Chirurgie cardiaque mini-invasive assistée par vidéothoracoscopie. Techniques Chirurgicales-Thorax 2010:42-519.
- Cheng DC, Martin J, Lal A, et al. Minimally invasive versus conventional open mitral valve surgery: a metaanalysis and systematic review. Innovations (Phila) 2011;6:84-103.
- Starnes BW, Andersen CA, Ronsivalle JA, et al. Totally percutaneous aortic aneurysm repair: experience and prudence. J Vasc Surg 2006;43:270-6.
- Bensley RP, Hurks R, Huang Z, et al. Ultrasoundguided percutaneous endovascular aneurysm repair success is predicted by access vessel diameter. J Vasc Surg 2012;55:1554-61.
- Oğuzkurt L, Gürel K, Eker E, et al. Ultrasound-guided puncture of the femoral artery for total percutaneous aortic aneurysm repair. Diagn Interv Radiol 2012;18:92-5.
- Hayashida K, Lefèvre T, Chevalier B, et al. Transfemoral aortic valve implantation new criteria to predict vascular complications. JACC Cardiovasc Interv 2011;4:851-8.
- Feldman T, Wasserman HS, Herrmann HC, et al. Percutaneous mitral valve repair using the edge-to-edge technique: six-month results of the EVEREST Phase I Clinical Trial. J Am Coll Cardiol 2005;46:2134-40.
- 20. Schmitto JD, Mokashi SA, Cohn LH. Minimally-invasive valve surgery. J Am Coll Cardiol 2010;56:455-62.